

AD_____

Award Number: DAMD17-01-1-0340

TITLE: Epstein-Barr Virus and Breast Cancer

PRINCIPAL INVESTIGATOR: Wing C. Chan, M.D.

CONTRACTING ORGANIZATION: University of Nebraska Medical Center
Omaha, Nebraska 68198-6810

REPORT DATE: September 2004

TYPE OF REPORT: Annual

PREPARED FOR: U.S. Army Medical Research and Materiel Command
Fort Detrick, Maryland 21702-5012

DISTRIBUTION STATEMENT: Approved for Public Release;
Distribution Unlimited

The views, opinions and/or findings contained in this report are those of the author(s) and should not be construed as an official Department of the Army position, policy or decision unless so designated by other documentation.

20050315 036

REPORT DOCUMENTATION PAGEForm Approved
OMB No. 074-0188

Public reporting burden for this collection of information is estimated to average 1 hour per response, including the time for reviewing instructions, searching existing data sources, gathering and maintaining the data needed, and completing and reviewing this collection of information. Send comments regarding this burden estimate or any other aspect of this collection of information, including suggestions for reducing this burden to Washington Headquarters Services, Directorate for Information Operations and Reports, 1215 Jefferson Davis Highway, Suite 1204, Arlington, VA 22202-4302, and to the Office of Management and Budget, Paperwork Reduction Project (0704-0188), Washington, DC 20503

1. AGENCY USE ONLY (Leave blank)		2. REPORT DATE September 2004	3. REPORT TYPE AND DATES COVERED Annual (1 Sep 2003 - 31 Aug 2004)
4. TITLE AND SUBTITLE Epstein-Barr Virus and Breast Cancer			5. FUNDING NUMBERS DAMD17-01-1-0340
6. AUTHOR(S) Wing C. Chan, M.D.			
7. PERFORMING ORGANIZATION NAME(S) AND ADDRESS(ES) University of Nebraska Medical Center Omaha, Nebraska 68198-6810 <i>E-Mail:</i> jchan@unmc.edu			8. PERFORMING ORGANIZATION REPORT NUMBER
9. SPONSORING / MONITORING AGENCY NAME(S) AND ADDRESS(ES) U.S. Army Medical Research and Materiel Command Fort Detrick, Maryland 21702-5012			10. SPONSORING / MONITORING AGENCY REPORT NUMBER
11. SUPPLEMENTARY NOTES			
12a. DISTRIBUTION / AVAILABILITY STATEMENT Approved for Public Release; Distribution Unlimited			12b. DISTRIBUTION CODE
13. ABSTRACT (Maximum 200 Words) Studies on the association of EBV with Breast cancer have had notably inconsistent results. This is attributable partly to two persistent methodological problems: the technical challenges of localizing EBV to tumor cells, and the failure to address the epidemiological perspective, which could contribute to variability in EBV prevalence across studies. Toward this end, we have collected more breast cancer samples from China and India to investigate geographic differences. We also performed EBV analysis on microdissected tumor cells from PCR positive, EBER ISH positive and PCR positive, EBER negative samples. Our data showed there is no significant difference between conventional PCR and real-time PCR when targeting EBNA1 sequence on whole section samples. There is also no significant difference in the proportion of positive samples in different geographic regions. When amplifying DNA from microdissected tumor cells, the rate of detection of EBV was lower than by whole section PCR alone, but much higher than by EBER ISH. The discrepancy between EBER ISH and PCR in microdissected tumor cells requires further investigation.			
14. SUBJECT TERMS Epstein-barr virus (EBV), breast cancer pathogenesis			15. NUMBER OF PAGES 13
			16. PRICE CODE
17. SECURITY CLASSIFICATION OF REPORT Unclassified	18. SECURITY CLASSIFICATION OF THIS PAGE Unclassified	19. SECURITY CLASSIFICATION OF ABSTRACT Unclassified	20. LIMITATION OF ABSTRACT Unlimited

NSN 7540-01-280-5500

Standard Form 298 (Rev. 2-89)
Prescribed by ANSI Std. Z39-18
298-102

Table of Contents

Cover.....	1
SF 298.....	2
Table of Contents.....	3
Introduction.....	4
Body.....	5
Key Research Accomplishments.....	9
Reportable Outcomes.....	10
Conclusions.....	11
References.....	12

INTRODUCTION

With more conflicted reports on the association of EBV with breast cancer (1-6), choosing more methodologies and including samples from different geographical areas with varying prevalence of EBV associated malignancies become more important (7). Several commonly used methods, such as PCR, Southern blot hybridization and immunohistochemistry all have limitations in this study (see the annual report –2003 for this award). During last year, after we have collected samples from China and India, we concentrated on two approaches to study these samples in accordance with the recommendation by National Cancer Institute: real-time quantitative PCR, which allows measurement of the amount of viral DNA in archival tissue samples, and laser capture microdissection to improve localization of viral DNA to benign or malignant components of a tissue sample (8). This combined approach greatly increased sensitivity and specificity of the study, but it was still difficult to exclude occasional contamination of tumor cells by infiltrating lymphocytes or the presence of free virus in the tissue. In situ hybridization techniques such as EBER ISH may overcome this problem, however, our data and other reports showed only focal expression of EBER in tumor cells in rare cases and absence of EBER positive tumor cells in most PCR positive samples. All these obstacles made the study of the association of EBV with breast cancer very challenging. We need to be extremely careful when setting up assays and in interpreting data, to avoid erroneous conclusions.

BODY

All 79 breast cancer samples from China and 100 cases from India were screened for the presence of EBV genome by conventional PCR and real-time quantitative PCR using primers flanking the EBV nuclear antigen 1 (EBNA-1) region. EBER ISH was performed on positive cases to determine whether EBV expression occurs in the tumor compartment or in the infiltrating lymphocytes. PCR for defective heterogeneous (Het) EBV was also carried out on these cases to detect EBER negative cases harboring the defective EBV genome (9). (For the information of DNA isolation and EBER ISH and primer sequences used in conventional PCR and real time PCR, see Annual report-2002 for this award).

Table 1. Summary of results on 79 Chinese cases

EBV positivity on PCR for EBNA1 or for het EBV			EBER ISH on PCR positive cases
Conventional PCR	Real-time quantitative PCR	Conventional PCR for het EBV	
57% (45/79)	50% (39/79)	2.5% (2/79)	58% (26/45)
			Limited to lymphocytes, including 7 cases that had both lymphocytes and endothelial cells staining

The study results of 79 Chinese cases are summarized in Table 1. (Due to the delay of the arrival of Indian samples, we haven't finished the entire project yet. The results on Indian samples will be summarized in the final report). There is no significant difference between conventional PCR and real-time PCR results. The EBV loads were very low in most cases except two cases which are under further investigation. The data also suggest het EBV may not be a major form of EBV present in breast cancer tissues. EBER ISH showed some staining in 26 out of 45 PCR positive cases, but the reactive cells were all infiltrating lymphocytes, including 7 cases with staining of endothelial cells (one example is shown in Figure 1.). Our findings suggest that EBV is not present in breast cancer cells or all breast tumors do not express detectable levels of EBERs, even in the presence of EBV genome. More sensitive and specific methods, such as PCR on microdissected tumor cells may need to be used in this study. The positive staining of some endothelial cells is an interesting finding since no previous report has been made. This suggests EBV can infect a broader spectrum of cell types than previously suggested.

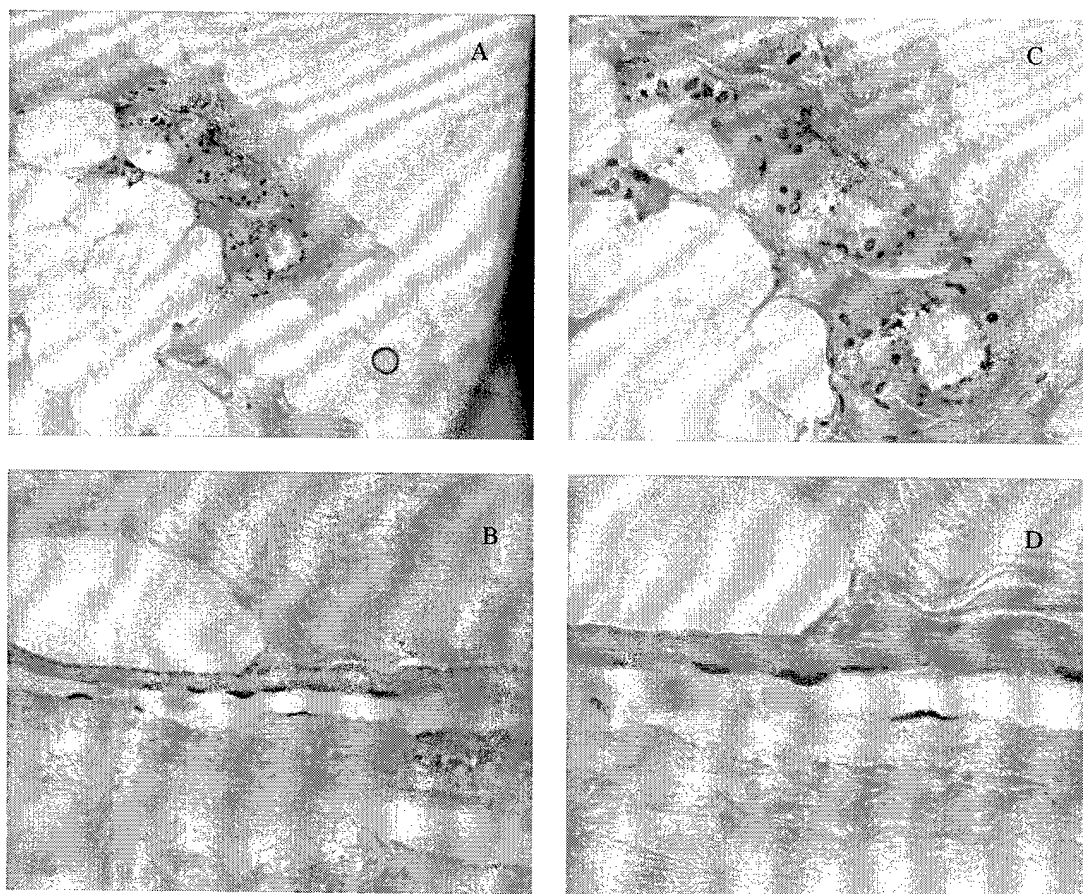

Figure 1. EBER ISH detected positive staining (dark blue cells) in some normal glandular cells in Panel A (low magnification) and Panel C (same section shown in higher magnification) in one case, some endothelial cells in Panel B (low power) and Panel D (high power) in another case.

We selected two groups of samples for microdissection study: samples that were PCR positive and EBER ISH positive in tumor or/and lymphocytes vs PCR positive but EBER negative samples. Positive tumor cells or infiltrating lymphocytes were microdissected from the EBER ISH sections using the Leica Laser Dissection System (Leica, Germany) in the first group. Tumor cells and lymphocytes randomly dissected from the H&E stained sections for the second group. Non-cellular fibrous tissue were also dissected as controls. DNA was isolated from microdissected cells (usually around 100 cells of each cell type were dissected from each sample). Usually one fourth of DNA was used to check DNA quality by amplifying the β -globin gene which generates two PCR products with lengths of 120 bp and 260 bp. The microdissected samples with amplifiable DNA underwent PCR of EBNA1. UNG system was incorporated in both PCR reactions to eliminate carry over contaminations. Both PCR reactions were amplified for 40 cycles.

The results of two representative samples are shown in Figure 2.

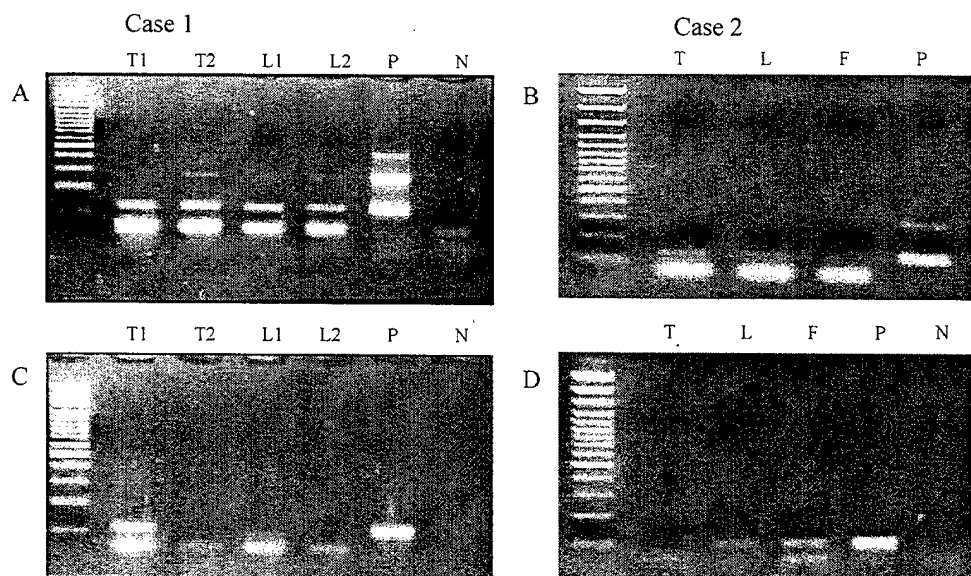

Figure 2. PCR on microdissected tumor cells (T), lymphocytes (L) and fibrous tissue (F) from two cases. Panel A & B are PCR products of β -globin showing there are amplifiable DNA in both cases. Panel C shows that only microdissected tumor cells are positive for EBNA1 in Case 1. Panel D shows microdissected lymphocytes and non-cellular fibrous control are positive in case 2. First lane in each panel is 100 bp DNA marker. P – Positive control of a B cell line harboring EBV genome. N- No template control.

Five cases from group1 and 8 cases from group 2 had amplifiable DNA for the study of the presence of EBV by amplifying the EBNA1 region. The results from group1 and group2 samples are summarized in Table 2. and 3, respectively.

Table 2. EBV positivity by PCR on microdissected cells from EBER ISH slides.

Case ID	Tumor cells	Lymphocytes
US39 ¹	+	-
US38 ²	-	-
US63 ²	+	+
US68 ²	-	+
CN15 ²	-	+

1 – Half tumor cells and some infiltrating lymphocytes were stained positive for EBER ISH in this case. 2 – Only few infiltrating lymphocytes were positive for EBER ISH in

these cases. Tumor cells were randomly microdissected from these cases.

Table 3. EBV positivity by on microdissected cells from H&E slides.

Case ID	Tumor cells	Lymphocytes	Fibrous tissue
US 1	+	-	NA
US 2	-	+	NA
US3	-	-	NA
US4	-	+	NA
CN1	+	-	-
CN2	-	+	+
CN3	+	+	-
CN4	+	-	NA

PCR amplifying EBNA1 on microdissected cells demonstrated high EBV positive rate (2/5 on group1 samples and 4/8 on group 2 samples) on tumor cells irrespective of EBER ISH status. Although the case number is small, the initial data suggest the “gold standard” EBER ISH for EBV associated malignancies may not reveal all EBV infections of breast carcinoma. However, while the PCR on the microdissected cells showed intriguing data, one of three non-cellular fibrous controls also showed positive result, which causes concerns about the interpretation of EBV infection without EBER expression. More cases need to be studied with extreme negative controls.

KEY RESEARCH ACCOMPLISHMENTS

- ❖ Established EBER in situ hybridization for localization of EBV infected cells.
- ❖ Assayed 100 USA cases, 79 China cases, 23 Saudi Arabia cases and 40 of Indian cases of breast carcinoma for EBV by PCR and EBER ISH.
- ❖ Developed Real-Time PCR assay for the EBNA1 region and also an assay for the defective EBV.
- ❖ Organized a data- base for the experimental findings.
- ❖ Developed LMD techniques for isolation of tumor cells and other cellular and non-cellular compartments in tissue sections.

REPORTABLE OUTCOMES:

An abstract titled " Epstein-Barr virus and breast cancer" was presented in the " Era of Hope – Department of Defense Breast Cancer Research Program meeting" on September 24-27, 2002 at Orlando, FL.

One technologist was trained for molecular biology and Laser microdissection techniques supported by this reward.

A couple of manuscripts are preparing based on the study of this award.

CONCLUSIONS:

Our study showed EBV positivity rate is around 40-50% by PCR on whole tissue sections for EBNA1. The positive rate is similar for different geographic areas. PCR on microdissected tumor cells also detected virus in 40-50% of specimens of PCR positive samples irrespective of EBER status. The data suggest EBER ISH may be not the definitive marker for EBV in breast carcinoma. However, the specificity of the PCR for intracellular virus needs to be confirmed by additional studies. Rarely normal glandular cells and quite often, endothelial cells were found to be positive besides infiltrating lymphocytes suggesting EBV may infect more cell types than previously suggested. The origin of EBV in breast tumor cells most likely come from infected infiltrating lymphocytes through cell to cell contact. Although it is possible that the neoplastic cells arise from normal breast glands that harbor EBV, it is uncommon to find infection of normal glandular tissue and EBERs is rarely demonstrated in a high proportion of tumor cells.

REFERENCES

1. Deshpande CG, Badve S, Kidwai N, Longnecker R. Lack of expression of the Epstein-Barr Virus (EBV) gene products, EBERs, EBNA1, LMP1, and LMP2A, in breast cancer cells. *Lab Invest.* 2002 Sep;82(9):1193-9.
2. Grinstein S, Preciado MV, Gattuso P, Chabay PA, Warren WH, De Matteo E, Gould VE. Demonstration of Epstein-Barr virus in carcinomas of various sites. *Cancer Res.* 2002 Sep 1;62(17):4876-8.
3. Xue SA, Lampert IA, Haldane JS, Bridger JE, Griffin BE. Epstein-Barr virus gene expression in human breast cancer: protagonist or passenger? *Br J Cancer.* 2003 Jul 7;89(1):113-9.
4. Murray PG, Lissauer D, Junying J, Davies G, Moore S, Bell A, Timms J, Rowlands D, McConkey C, Reynolds GM, Ghataura S, England D, Carroll R, Young LS. Reactivity with A monoclonal antibody to Epstein-Barr virus (EBV) nuclear antigen 1 defines a subset of aggressive breast cancers in the absence of the EBV genome. *Cancer Res.* 2003 May 1;63(9):2338-43.
5. Herrmann K, Niedobitek G. Lack of evidence for an association of Epstein-Barr virus infection with breast carcinoma. *Breast Cancer Res.* 2003;5(1):R13-7.
6. Preciado MV. Lack of evidence for an association of Epstein-Barr virus infection with breast carcinoma--another point of view. *Breast Cancer Res.* 2003;5(4):E6.
7. Glaser SL, Hsu JL, Gulley ML. Epstein-Barr virus and breast cancer: state of the evidence for viral carcinogenesis. *Cancer Epidemiol Biomarkers Prev.* 2004 May;13(5):688-97.
8. Wong M, Pagano JS, Schiller JT, Tevethia SS, Raab-Traub N, Gruber J. New associations of human papillomavirus, Simian virus 40, and Epstein-Barr virus with human cancer. *J Natl Cancer Inst.* 2002 Dec 18;94(24):1832-6.
9. Gan YJ, Razzouk BI, Su T, Sixbey JW. A defective, rearranged Epstein-Barr virus genome in EBER-negative and EBER-positive Hodgkin's disease. *Am J Pathol.* 2002 Mar;160(3):781-6.

APPENDICES

The PI's contacting information

Dr. Wing C. Chan, MD
Department of Pathology and Microbiology
University of Nebraska Medical Center,
983135 Nebraska Medical Center
Omaha, NE, 68198-3135

Tel: 402-559-7684
Fax: 402-559-6018
E-mail: jchan@unmc.edu